An Approach to Papilledema

Prem S. Subramanian, MD, PhD
Professor of Ophthalmology, Neurology, and Neurosurgery
Vice Chair for Academic Affairs, Ophthalmology
Division Head, Neuro-Ophthalmology
University of Colorado School of Medicine
Aurora, Colorado, USA





No relevant financial disclosures





Learning objectives

- 1. Distinguish true papilledema from pseudopapilledema using examination and ancillary testing methods
- 2. Differentiate optic disc swelling from elevated intracranial pressure from other disorders
- 3. Initiate a directed and timely workup for underlying causes of papilledema
- 4. Institute a management plan based on best available evidence





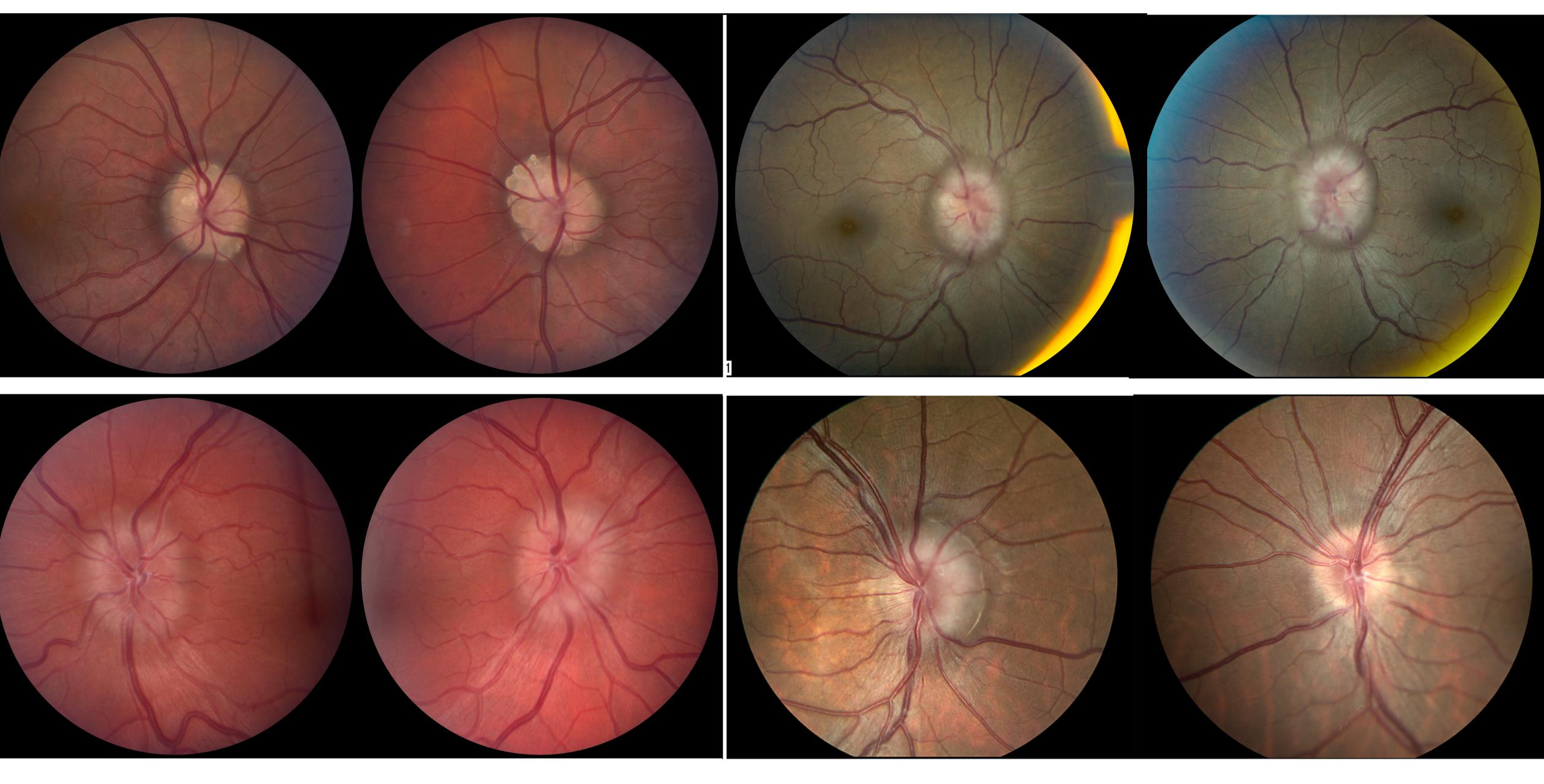



uchealth

Ancillary testing

Visual fields

- Automated perimetry
- Goldmann (kinetic) perimetry

Echography

- B-scan
- A-scan + B-scan

Optical coherence tomography

- Peripapillary retinal nerve fibre layer
- Macular GCIPL complex
- OCT-A





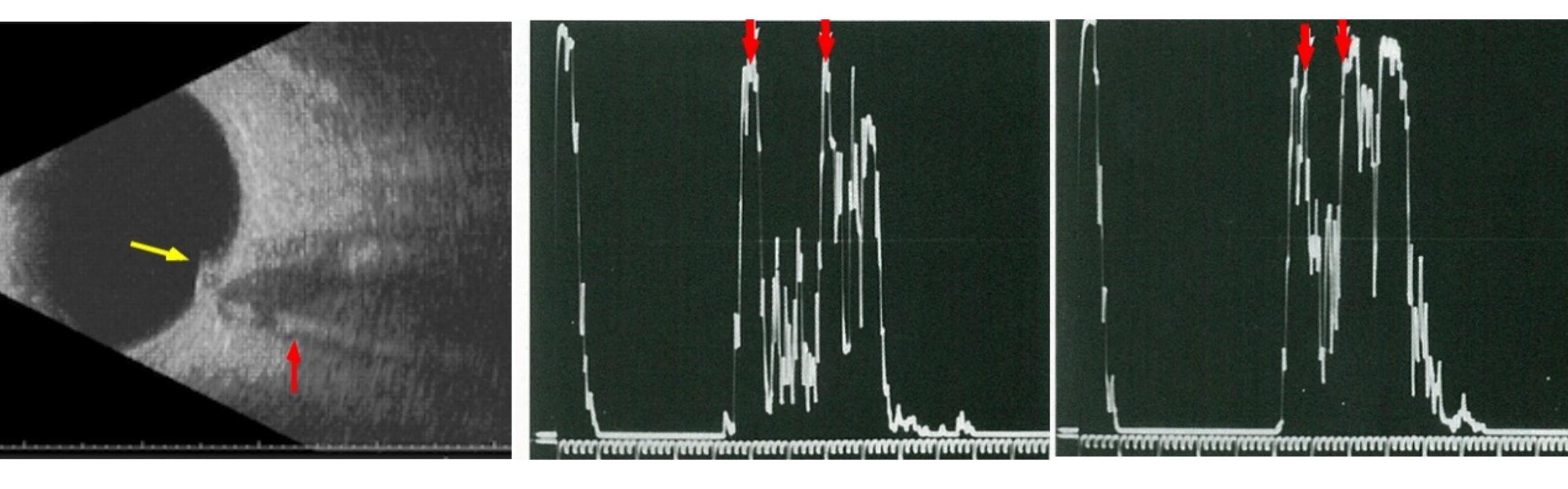

Kohlil et al. 43rd Annual Meeting of NANOS, Washington DC 2017

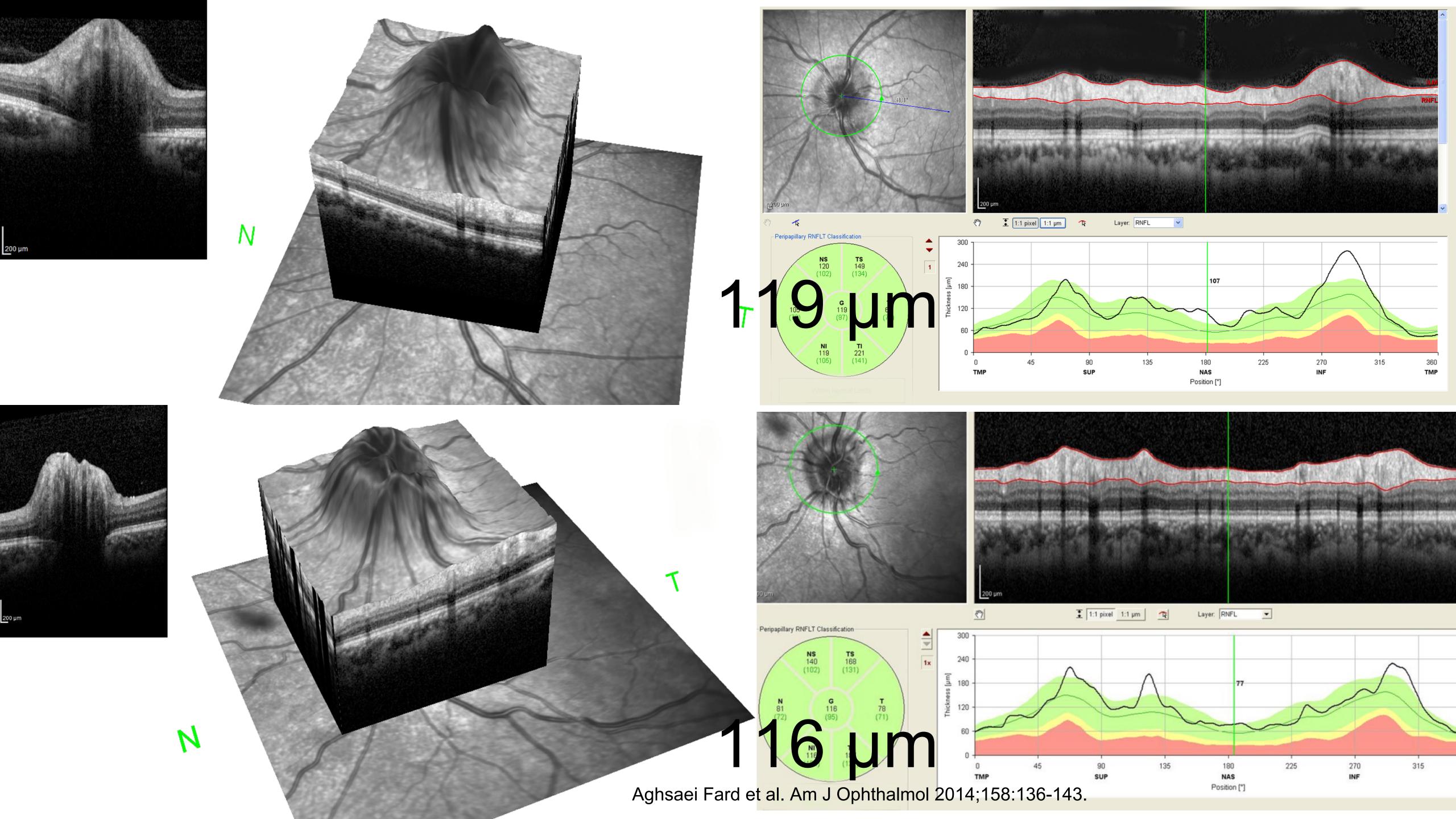

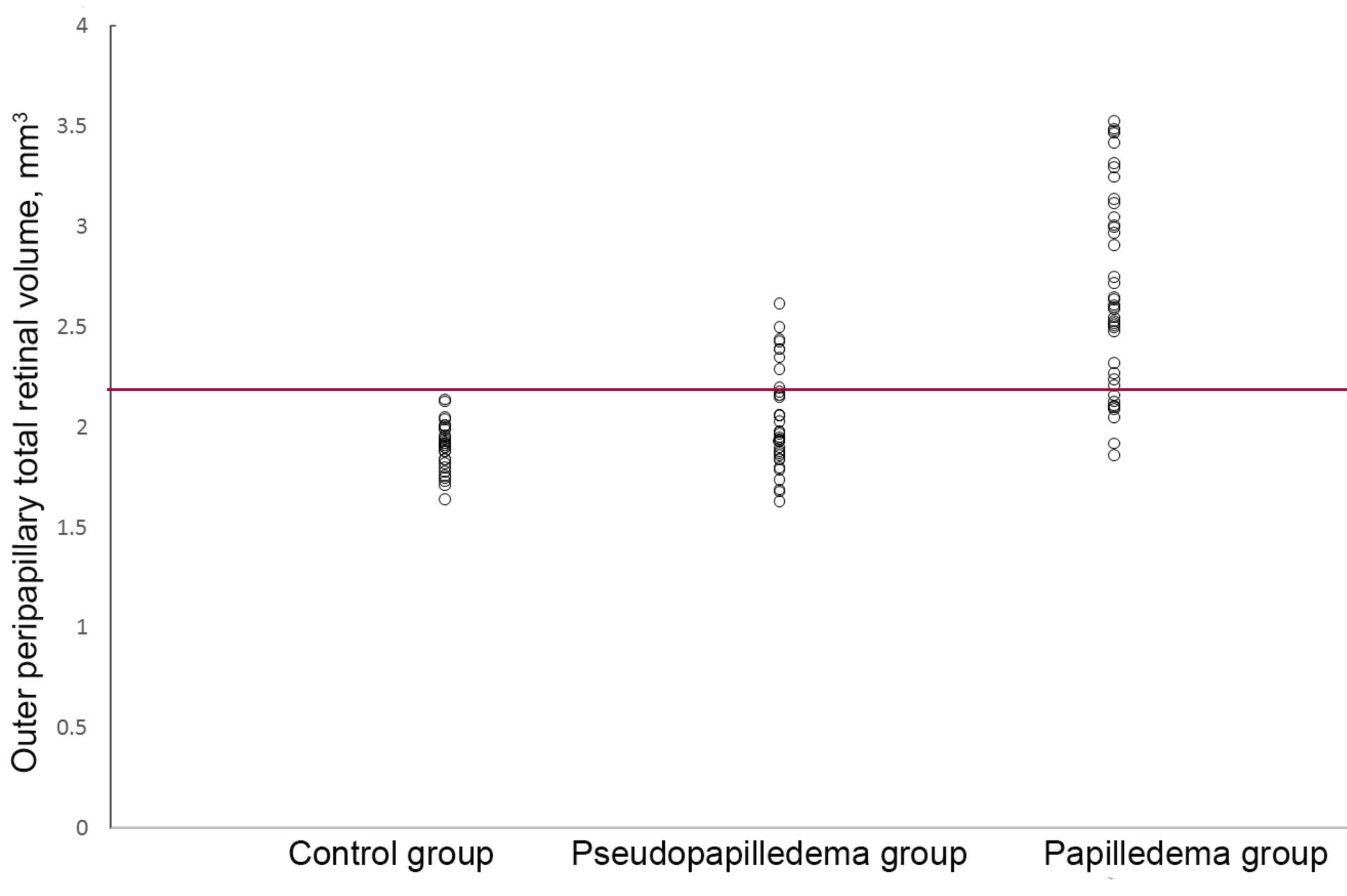

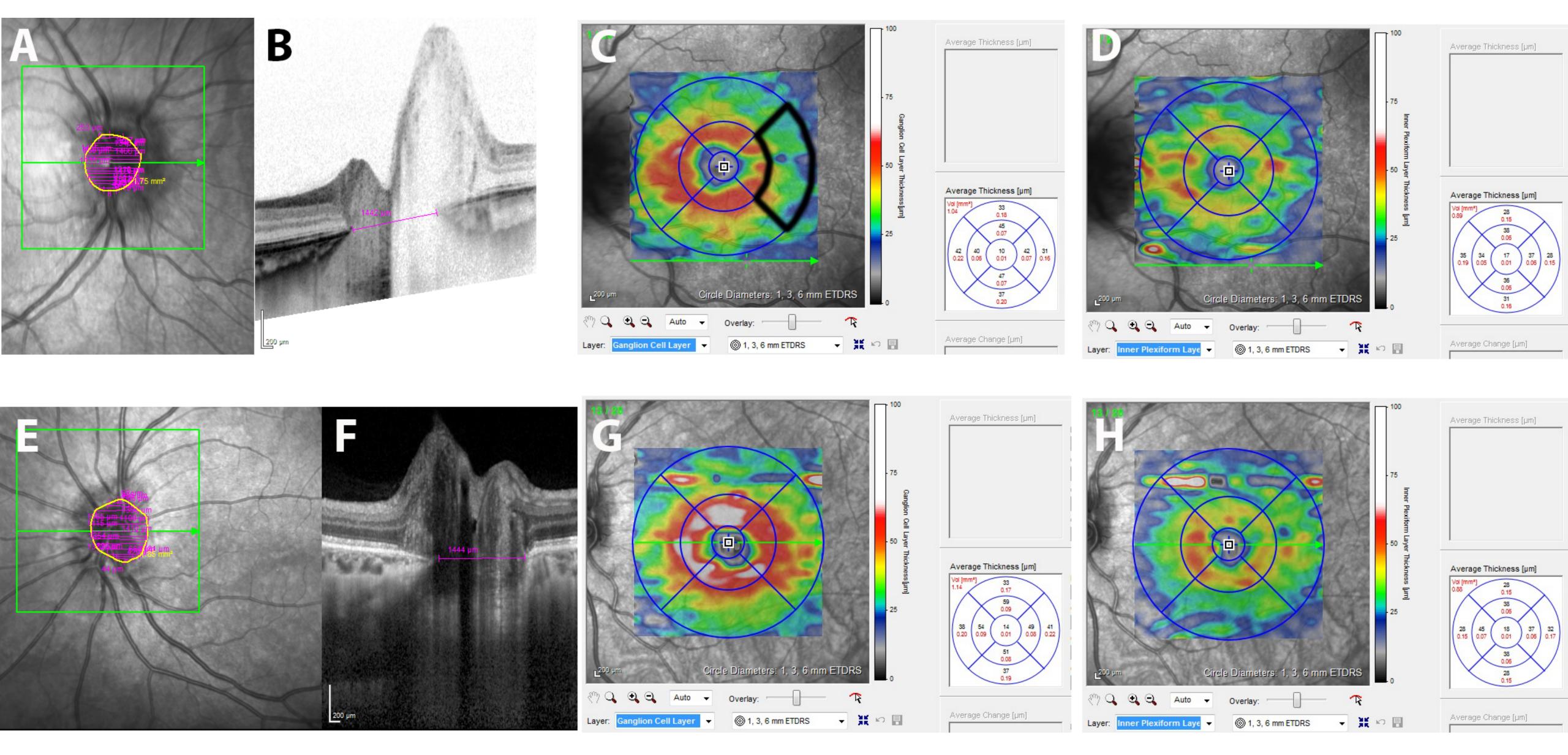

Aghsaei Fard et al. J Neuroophthalmol 2019;39:28-34

Papilledema vs disc swelling from other causes

Severity of vision loss vs disc swelling
Accompanying symptoms
Timing/onset of findings

Unilateral vs bilateral?

Presence of hemorrhages?

Cotton wool spots?

Demographics?





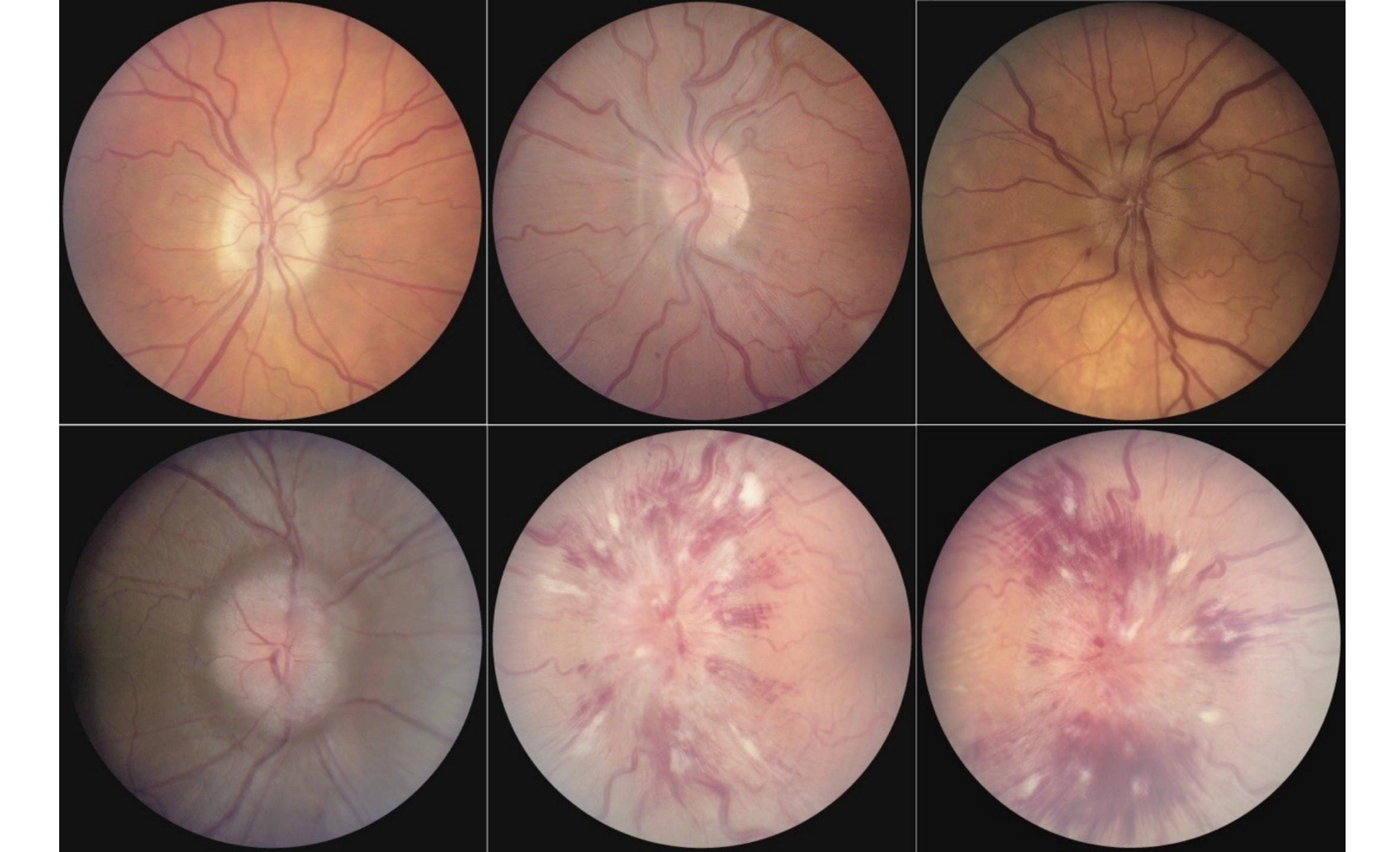

Idiopathic Intracranial Hypertension (IIH)

AKA pseudotumor cerebri

Elevated intracranial pressure without identifiable anatomic cause

Diagnosis generally conforms to modified Dandy criteria

Elevated ICP

Normal CSF contents

No focal neurological deficits (except...)

Normal neuroimaging

All criteria must be satisfied!!





Revised diagnostic criteria for the pseudotumor cerebri syndrome in adults and children

- 1. Required for diagnosis of pseudotumor cerebri syndrome^a
 - A. Papilledema
 - B. Normal neurologic examination except for cranial nerve abnormalities
 - C. Neuroimaging: Normal brain parenchyma without evidence of hydrocephalus, mass, or structural lesion and no abnormal meningeal enhancement on MRI, with and without gadolinium, for typical patients (female and obese), and MRI, with and without gadolinium, and magnetic resonance venography for others; if MRI is unavailable or contraindicated, contrast-enhanced CT may be used
 - D. Normal CSF composition
 - E. Elevated lumbar puncture opening pressure (≥250 mm CSF in adults and ≥280 mm CSF in children [250 mm CSF if the child is not sedated and not obese]) in a properly performed lumbar puncture

Findings

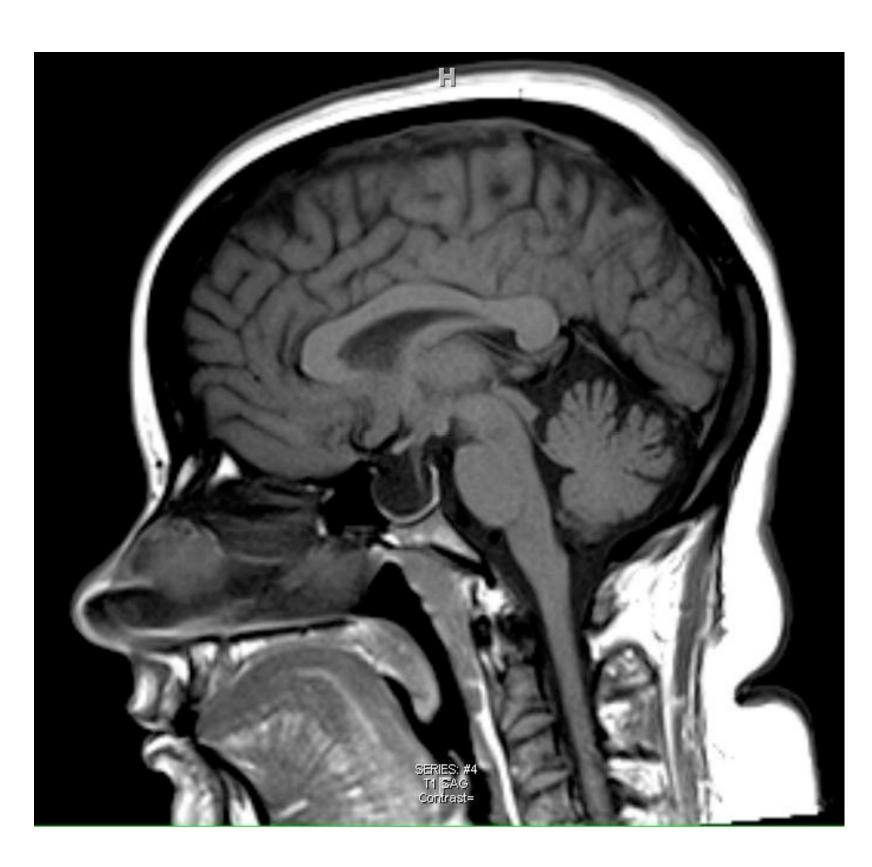

Smooth tapering stenosis or hypoplasia

Focal stenosis

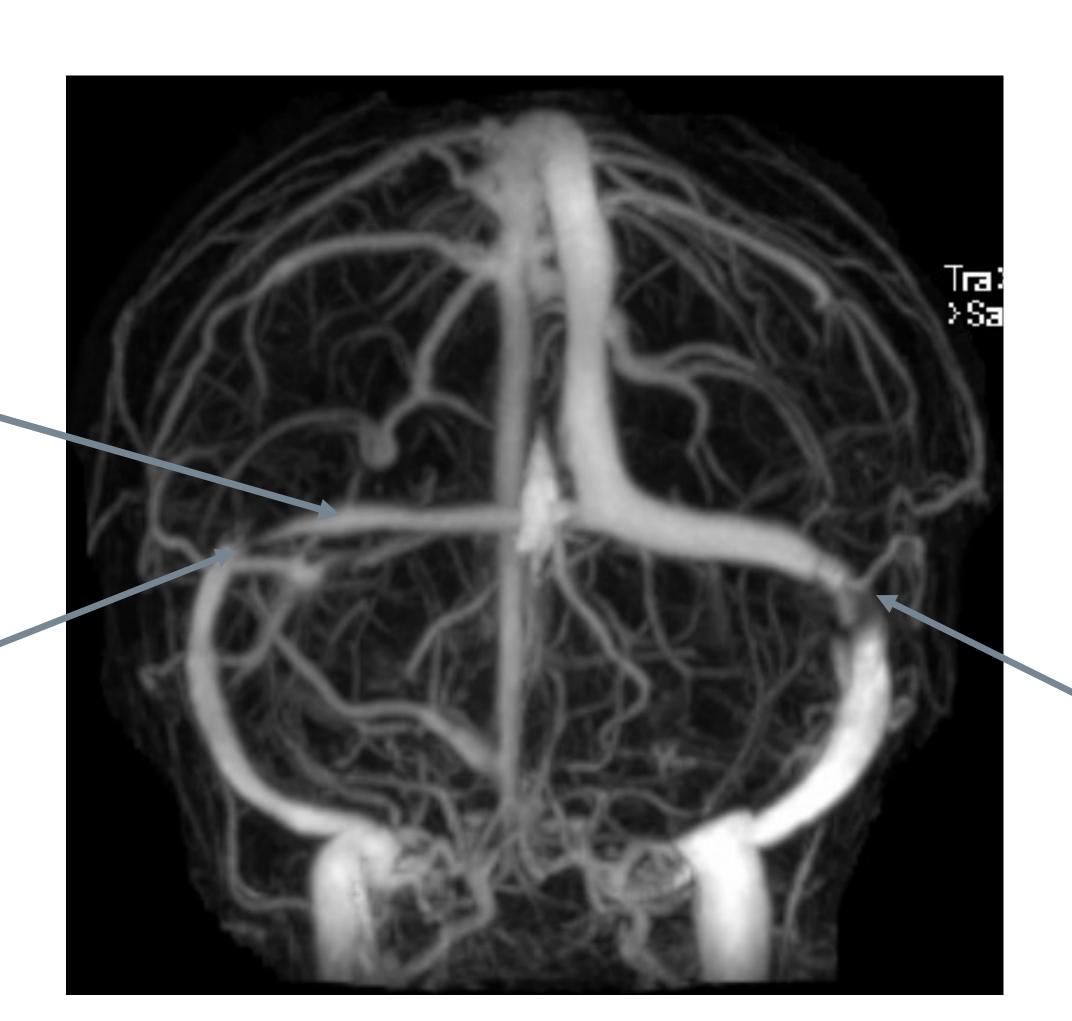

Focal stenosis





IIH Treatment Trial

Double-masked, randomized placebo controlled trial of IIH treatment

- Mild pseudotumor cerebri
 - -2 dB < MD < 7 dB
- Study drug up to 4 g/day
- Outcomes compared at 1 yr, longterm followup to 5 years

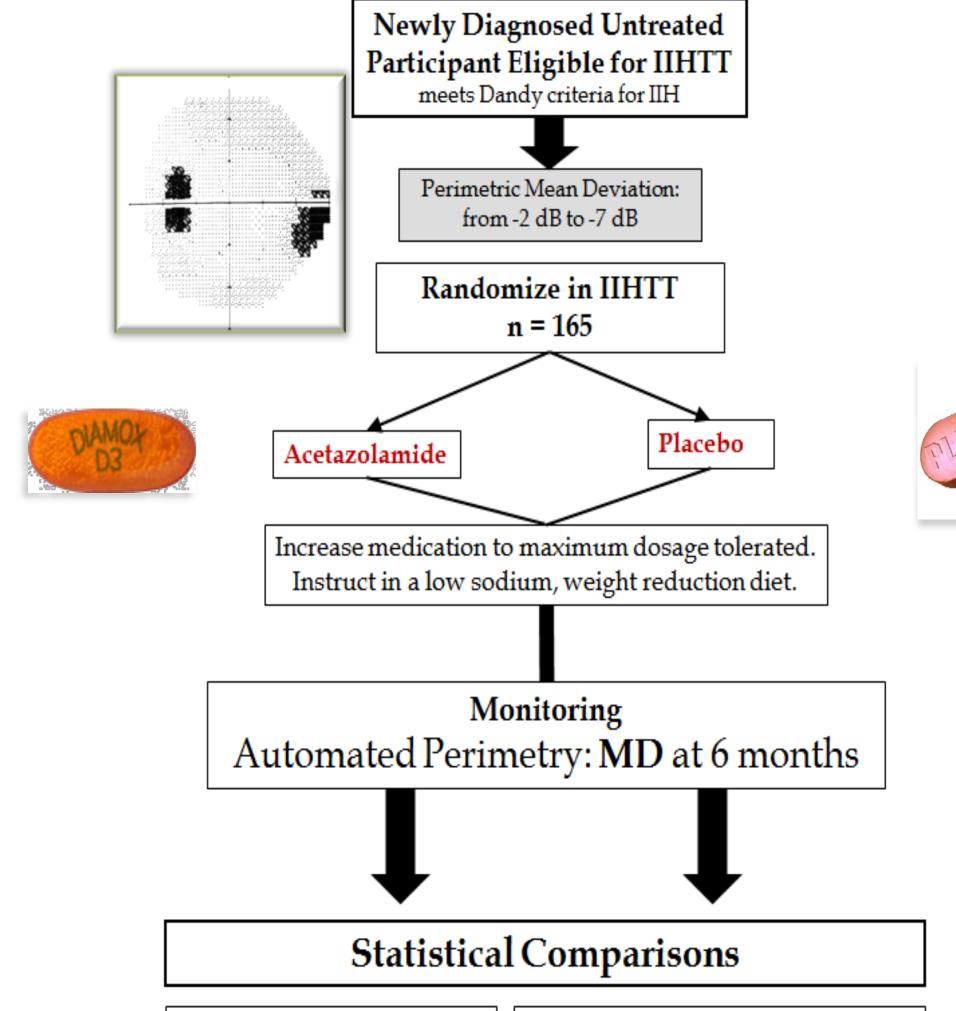

Is acetazolamide + diet superior to placebo + diet in improving visual field function over six months?

Secondary measures at six months: Change of optic disc edema Change in quality of life Change in CSF pressure







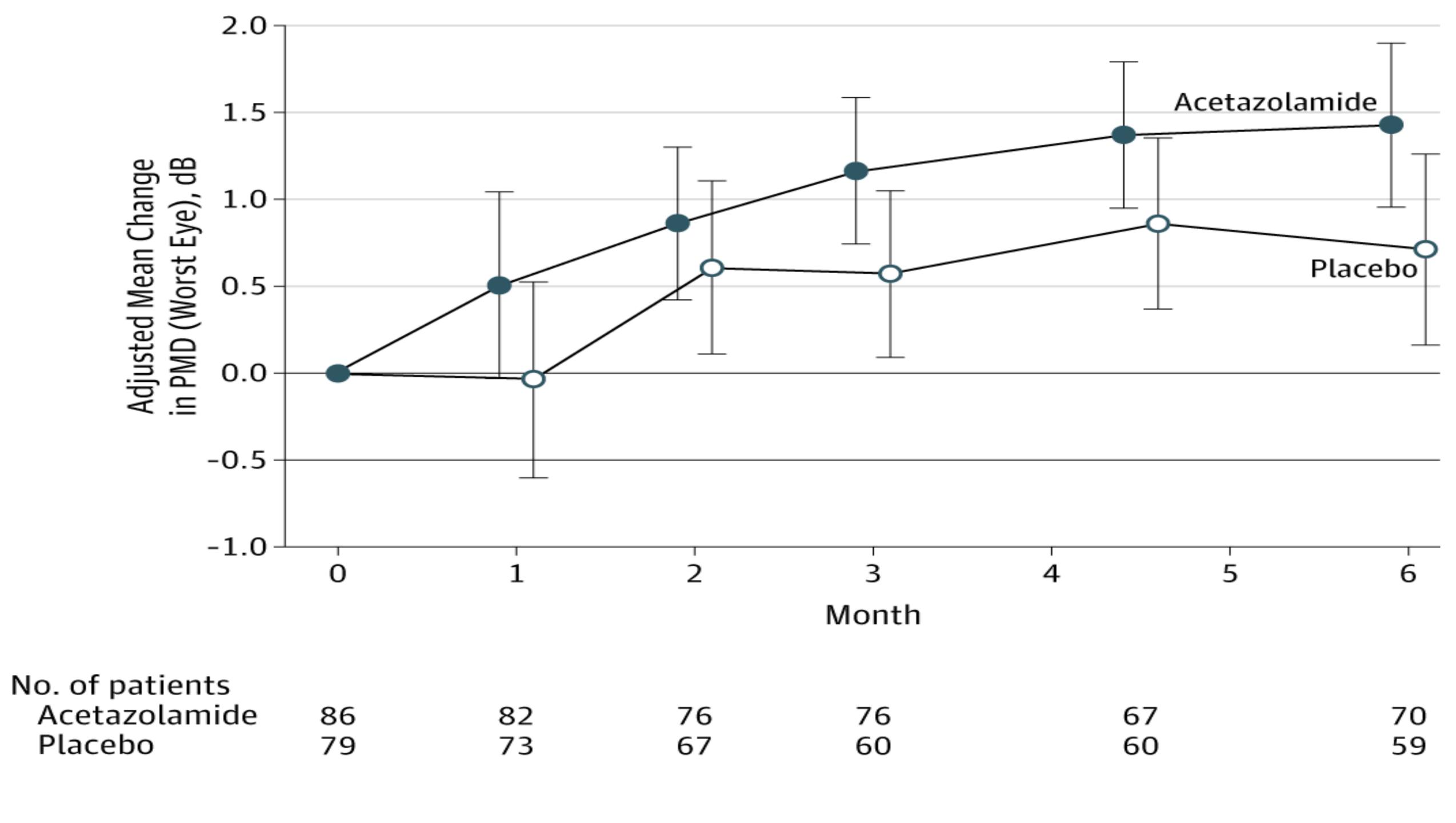

Change in Papilledema Grade Worse Eye

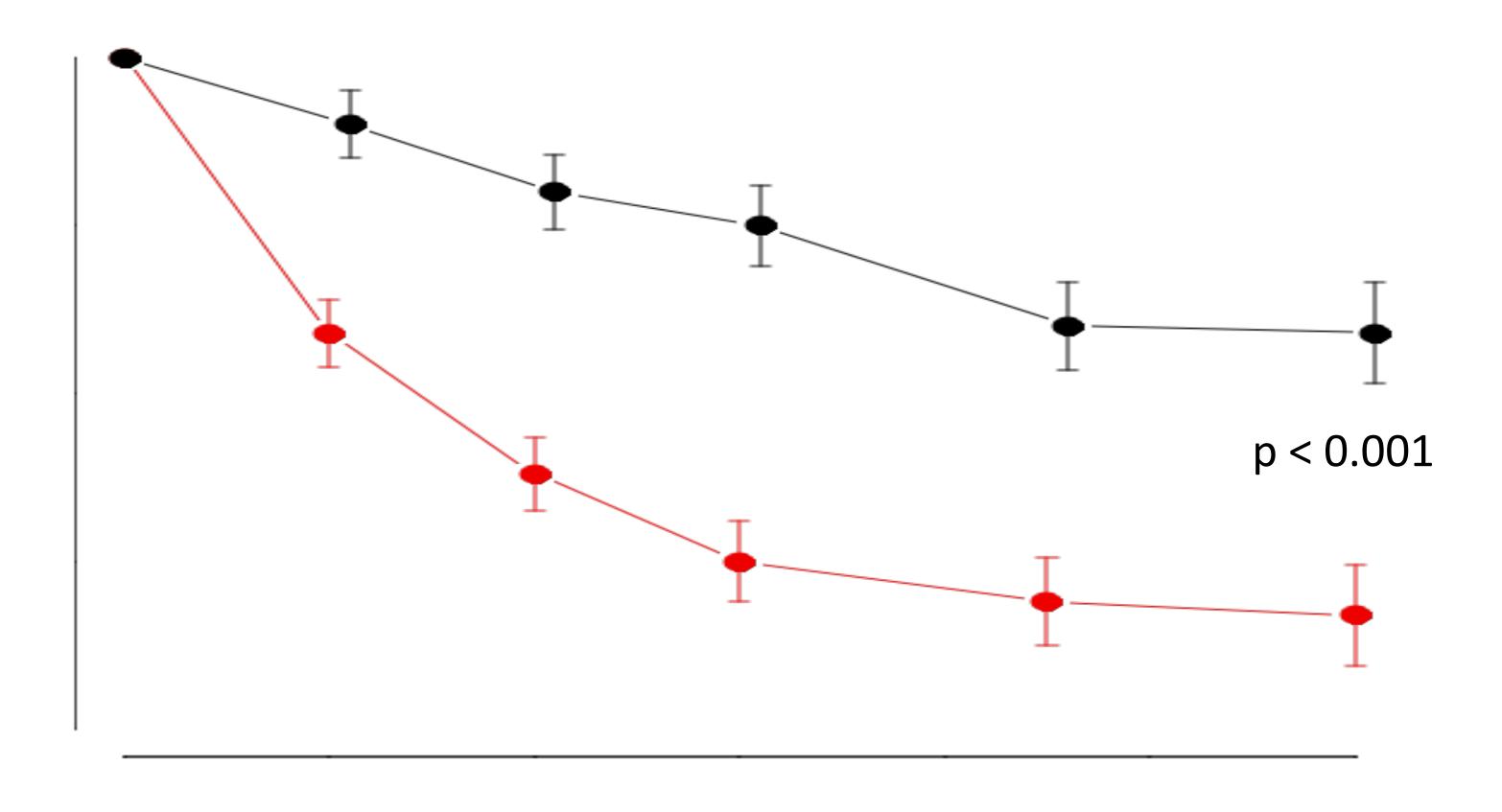

Grades of Papilledema o 1 2 3 4 5

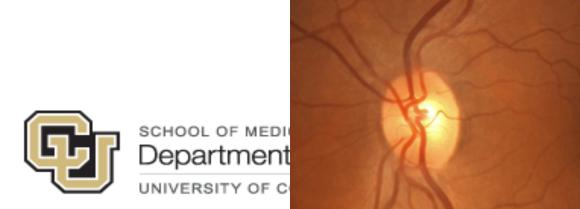

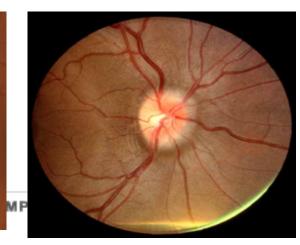

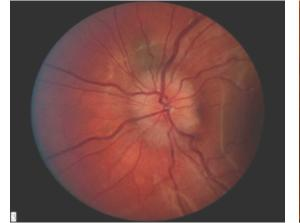

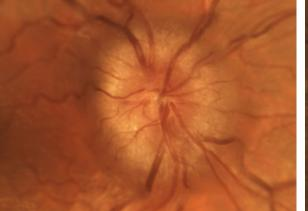

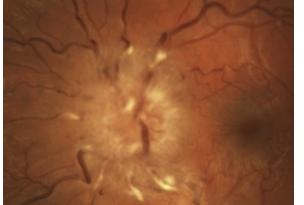

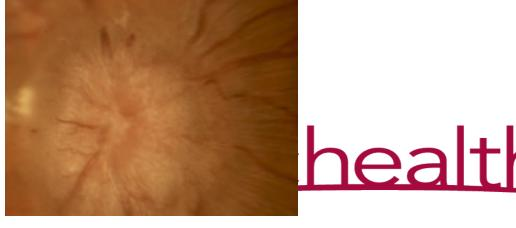

IIHTT Conclusions

Acetazolamide combined with weight loss is more effective than weight loss alone

Effect on papilledema and quality of life

More severe vision loss/papilledema may benefit even more

Does not address worse than -7 dB!!





Seve

Department of Ophthalmology

UNIVERSITY OF COLORADO ANSCHUTZ MEDICAL CAMPUS

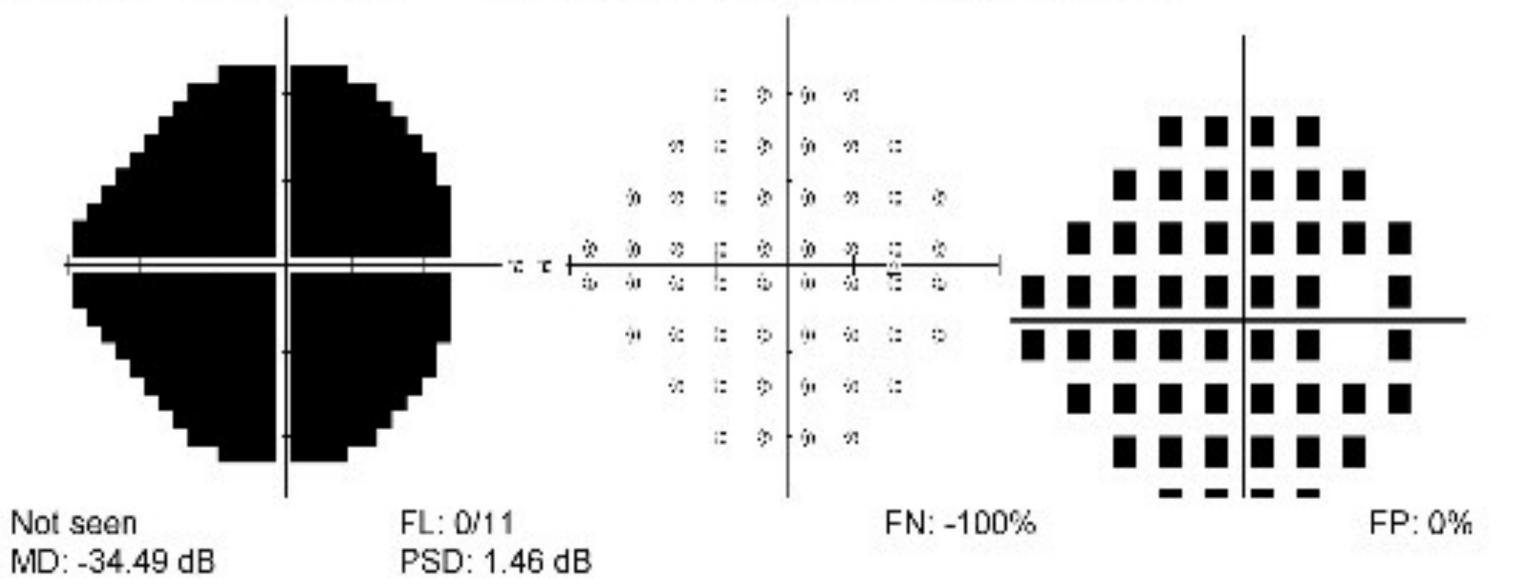

Pattern Deviation not shown for severely depressed fields. Refer to Total Deviation.

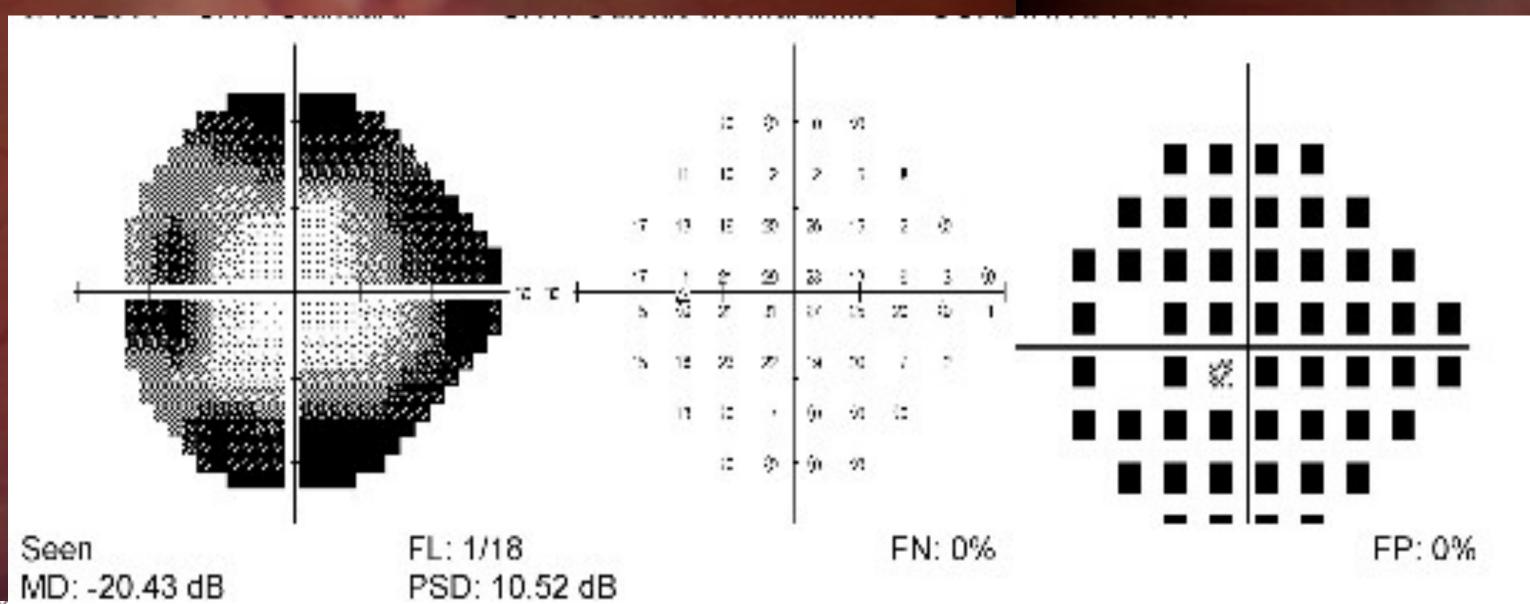

Pattern Deviation not shown for severely depressed fields. Refer to Total Deviation.

uchealth

Conclusions

- 1. Use appropriate testing methods to diagnose papilledema
 - Misdiagnosis is frequent
 - Can lead to unnecessary workup and treatment
- 2. Obtain timely imaging and lumbar puncture
- 3. Exclude secondary cause of papilledema/high ICP
- 4. Achieve long-term remission of disease



